



Medical gallery of David Richfield 2014

David Richfield

Abstract

This is a gallery of images contributed to Wikimedia projects by David Richfield by 2014.

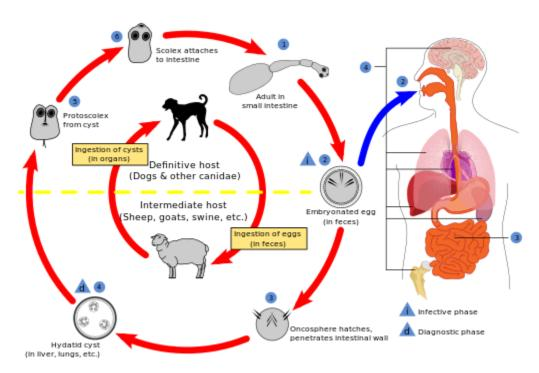

Figure 1 | Life cycle of Echinococcus.

David Richfield ***Author correspondence**: <u>by online form</u> Licensed under: <u>CC-BY-SA</u> *Received 26-07-014; accepted 27-07-014*



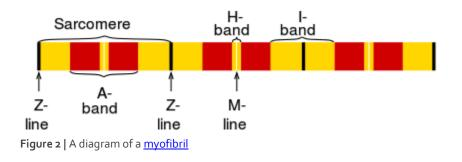

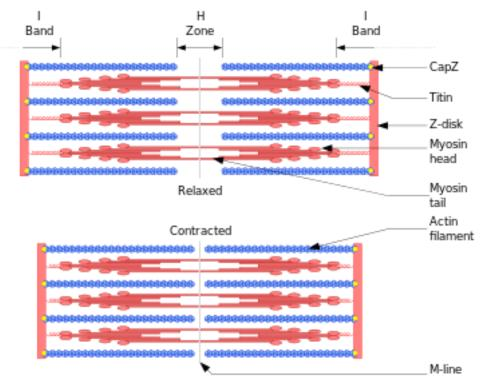

Figure 3 | A diagram of the movement of the units of a myofibril.

CC



WikiJournal of Medicine, 2014, 1(2) doi: <u>10.15347/Wjm/2014.009</u> Figure Article



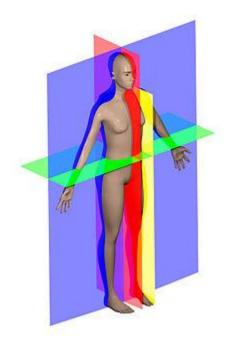

Figure 4 | Anatomical planes, including median (red), parasagittal (yellow), frontal or coronal plane (blue) and transverse or axial plane (green).

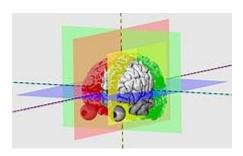

Figure 5 | Anatomical planes through a model of a human brain with eyes but excluding optic nerves, including median (red), parasagittal (yellow), frontal or coronal plane (green) and transverse or axial plane (blue).

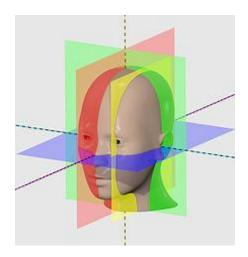

Figure 6 | Anatomical planes, including median (red), parasagittal (yellow), frontal or coronal plane (green) and transverse or axial plane (blue).